

# A Prospective Study on the Prevalence of Nail Bed Injuries and Surgical Repair in Children

Mohd. Raziq Ansari<sup>1</sup>, Anurag Shukla<sup>2\*</sup>

<sup>1</sup>Assistant Professor, <sup>2\*</sup>Associate Professor, Department of Orthopaedics, Era's Lucknow Medical College and Hospital, Lucknow, Uttar Pradesh, India.

#### **ABSTRACT**

**Introduction:** Nail bed injury is one of the most common hand injuries in children. Although, controversy exists regarding the management of minor nail injuries. It is universally known that severe nail bed injuries should be repaired to minimize long time deformities.

**Methodology:** 252 total number of nail bed injury cases were included in this study. This study conducted in the department of Orthopaedics, Era's Lucknow Medical College and Hospital. The duration of study over a period of two years.

**Results:** We suggested that mechanism of injury occur mostly by door crush injuries (71.4%) in this study followed by other injuries. In 68.2% cases nail were reviewed and 31.7% nail were lost out of 252 cases.

**Conclusion:** This study concludes that, in children, surgical repair of the nail bed gives a reliable good functional and cosmetic outcome.

**Keywords:** Nail Bed Injuries, Surgical Repair, Distal Finger Injury.

### \*Correspondence to:

Dr. Anurag Shukla,

Associate Professor,

Department of Orthopaedics.

Era's Lucknow Medical College and Hospital,

Lucknow. Uttar Pradesh. India.

**Article History:** 

Received: 15-04-2017, Revised: 04-05-2017, Accepted: 27-05-2017

Access this article online	
Website: www.ijmrp.com	Quick Response code
DOI: 10.21276/ijmrp.2017.3.3.097	

# INTRODUCTION

Nail is a specific structure found only in primates. Though, other mammals have modification of these. The nail helps to increase the sensory perception in the pulp. It also helps in picking up small objects. The loss or deformity of nails are not only unaesthetic in appearance but can be functionally devastating. understanding of nail anatomy is very much essential for proper treatment of various conditions affecting it. Nail forms at approximately 10 weeks of intrauterine life from sole plate appearing on dorsum of each finger. A well-grown nail indicates maturity of the foetus at birth. From the epidemiological point of view, most fingernail injuries are caused by crush trauma. It involves children and young adults.<sup>2-4</sup> Around in 50% of cases, fingernail injuries are linked with phalangeal fractures. It has been observed that when a trauma occurs, nail generation stops for about 21 days. Following this phase, an increase in growth rate is observed for the next 50 days and a decrease is found for 30 subsequent days. Nail growth is normal after 100 days following trauma.5 At this time, a transversal thickening of the nail represents signs of the pre-existing trauma. In primary care, it is very important to achieve a smooth nail bed without scars. Therefore, the wound must be precisely sutured in order to

prevent any other malformations. If there is a scar on the dorsal roof then it leaves an opaque streak on the nail plate. A germinal matrix scar leaves a split or no nail growth whereas if the scar is on the sterile matrix, a detachment of the nail may occur distal to the injury. The final result should be evaluated after 1 year of the trauma. Fingertip injuries are the most common traumatic conditions presenting to surgeons and emergency departments. Nail bed repair with fine, absorbable suture has been the treatment of choice for removal of the nail plate injuries. <sup>6-8</sup> The cyanoacrylate group of tissue adhesives has been used widely in both traumatic and surgical wound closures. This material polymerizes with a basic substance creating a strong, stable bond. 4it has been reported by several studies that cyanoacrylate tissue adhesives are as effective as suture in the management of lacerations, producing a fast and cosmetic closure. <sup>9-13</sup>

There are no controlled trials comparing the use of 2-octylcyanoacrylate, more commonly known as Dermabond (Ethicon, Inc., Somerville, NJ), versus suture to repair nail bed lacerations. Stanislas et al and Richards et al observed good results using a tissue adhesive to secure the nail plate under the eponychial fold after suture repair of nail bed injuries. 14-15

#### **MATERIALS & METHODS**

#### Study Population

252 total number of nail bed injury cases were included.

#### Study Area

This study conducted in the department of Orthopaedics, Era's Lucknow Medical College and Hospital.

#### **Study Duration**

The duration of study over a period of two years.

#### **Data Collection**

Injuries were separated into those involving the nail alone and those with more extensive trauma to the soft tissue of the fingertip or with distal phalanx fracture. The area of nail bed involved was defined anatomically as distal, middle, or proximal nail bed and dorsal or palmar nail fold. Nail bed repairs were performed under loupe magnification and tourniquet control.

## **Data Analysis**

Data were analyzed by using Microsoft excel.

#### **RESULTS**

In this study we were included total 284 cases of nail injuries. Among the all cases we get 88.8% cases of nail bed injury and rest from distal finger injury. In our study, 57.9% were male and 42.1% female. This study showed, 59.5% cases were belongs to 0-4 age group followed by 5-8 (19.1%), 9-12(21.4%) age group. We suggested that mechanism of injury occur mostly by door crush injuries (71.4%) in this study followed by other injuries. In 68.2% cases nail were reviewed and 31.7% nail were lost out of 252 cases. We suggested the grading according to Zook e.g.et al which showed in figure 1.

Table 1: Distribution of cases according to injury

Injury	n	%
Distal Finger Injury	32	11.2%
Nail Bed Injury	252	88.8%
Total	284	100%

Table 2: Distribution of cases according to gender

Gender	n	%
Male	146	57.9%
Female	106	42.1%
Total	252	100%

Table 3: Distribution of cases according to age group

Age Group	n	%
0-4	150	59.5%
5-8	48	19.1%
9-12	54	21.4%
Total	252	100%

Table 4: Distribution of cases according to mechanism of injuries

,		
Mechanism Of Injuries	n	%
Door Crush Injury	180	71.4%
Crush Between Objects Like Bricks,	38	15.2%
Stones		
By Sharp Object Like Glass, Knife	22	8.7%
Others	12	4.7%
Total	252	100%

Table 5: Distribution of cases according to nail reviewed and lost

Nail	n	%
Were Reviewed	172	68.2%
Were Lost	80	31.7%
Total	252	100%

Figure 1: This figure showed grading according to Zook e.g.et al

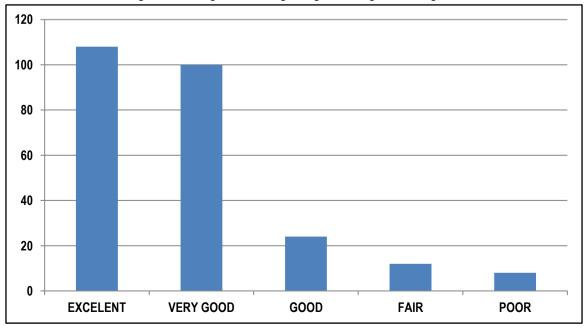

#### DISCUSSION

Nail bed injury is one of the most common hand injuries in children. Although, controversy exists regarding the management of minor nail injuries. It is universally known that severe nail bed injuries should be repaired to minimize long time deformities. The long finger was most commonly injured as it pretends beyond the other fingers. The distal and middle third of the nail bed was also mostly injured for the same reason. Crush injury between two heavy objects seems to be the most common injuries of fingers. It is happened when children tend to hold the doors to stand up and the doors closes suddenly due to various reasons. It is reported that male children seem to more commonly injure in the ratio of 3:2. The result of simple lacerations with intact nail plate was much better than crushed, avulsed nail bed with nail plate. Most of the deformities are seen in nail bed. It was just approximated as the vascularity of the fingertip was inactive. Fracture of the distal phalanx was 70% much higher than the accepted incidence in other studies. This can be explained on the basis of the severity of the nail bed injuries. It is surprising that most of the finger tips which had slow circulation recovered and survived.

Results that appeared to be most important to the patients fell into functional and cosmetic categories. It is found by patient complaints that nail splitting was the most serious problem. Other major complaints are nail roughness, which caused snagging and enough lack of adherence to gather dirt and cause catching, and bending. If the nail was greater than two thirds adhered then significant problems were not encountered and the deformity was primarily cosmetic.

#### **CONCLUSION**

This study conclude that

- 1. In children, surgical repair of the nail bed gives a reliable good functional and cosmetic outcome.
- 2. Nail plate replacement and fixation are as important as the repair.
- 3. In most of the injuries, nail plate need to be just elevated from the nail bed.
- 4. Severe nail bed injuries can be prevented by care full fold and nail bed repair.

#### REFERENCES

- 1. Zook EG, Brown RE. The Perionychium. Philadelphia: W.B. Saunders Company; 2002. Hand Clinics; 553–623.
- 2. Doraiswamy NV, Baig H. Isolated fingertip injuries in children: incidence and aetiology. Injury 2000; 31(8): 571–3.
- 3. Salazard B, Launay F, Desouches C, Samson P, Jouve JL, Magalon G. Fingertip injuries in children: 81 cases with at least one year follow-up. Rev Chir Orthop Reparatrice Appar Mot 2004; 90(7):621–7.
- 4. Zook EG, Guy RJ, Russell RC. A study of nail bed injuries. Causes, treatment and prognosis. J Hand Surg 1984; 9A:247–52.

- 5. Baden HP. Regeneration of the nail. Arch Dermatol 1965; 91:619–20.
- 6. Ashbell TS, Kleinert HE, Putcha SM, Kutz JE. The deformed finger nail, a frequent result of failure to repair nail bed injuries. J Trauma 1967;7:177–90.
- 7. Stevenson TR. Fingertip and nailbed injuries. Orthop Clin North Am 1992;23:149–59.
- 8. Zook EG, Guy RJ, Russell RC. A study of nail bed injuries: causes, treatment, and prognosis. J Hand Surg 1984;9A:247–52.
- 9. Sinha S, Naik M, Wright V, Timmons J, Campbell AC. A single blind, prospective, randomized trial comparing n-butyl 2-cyanoacrylate tissue adhesive (Indermil) and sutures for skin closure in hand surgery. J Hand Surg 2001;26B:264–65.
- 10. Quinn J, Wells G, Sutcliffe T, Jarmuske M, Maw J, Stiell I, Johns P. A randomized trial comparing octylcyanoacrylate tissue adhesive and sutures in the management of lacerations. JAMA 1997;277:1527-30.
- 11. Quinn JV, Drzewiecki A, Li MM, Stiell IG, Sutcliffe T, Elmslie TJ, Wood WE. A randomized, controlled trial comparing a tissue adhesive with suturing in the repair of pediatric facial lacerations. Ann Emerg Med 1993;22:1130–35.
- 12. Singer AJ, Hollander JE, Valentine SM, Turque TW, McCuskey CF, Quinn JV. Prospective, randomized, controlled trial of tissue adhesive (2-octylcyanoacrylate) vs standard wound closure techniques for laceration repair. Stony Brook Octylcyanoacrylate Study Group. Acad Emerg Med 1998;5:94–9.
- 13. Singer AJ, Quinn JV, Clark RE, Hollander JE. Closure of lacerations and incisions with octylcyanoacrylate: a multicenter randomized controlled trial. Surgery 2002;131: 270–76.
- 14. Stanislas JM, Waldram MA. Keep the nail plate on with Histoacryl. Injury 1997;28:507–8.
- 15. Richards AM, Crick A, Cole RP. A novel method of securing the nail following nail bed repair. Plast Reconstr Surg 1999:103:1983–85.

Source of Support: Nil.

Conflict of Interest: None Declared.

**Copyright:** © the author(s) and publisher. IJMRP is an official publication of Ibn Sina Academy of Medieval Medicine & Sciences, registered in 2001 under Indian Trusts Act, 1882.

This is an open access article distributed under the terms of the Creative Commons Attribution Non-commercial License, which permits unrestricted non-commercial use, distribution, and reproduction in any medium, provided the original work is properly cited.

**Cite this article as:** Mohd. Raziq Ansari, Anurag Shukla. A Prospective Study on the Prevalence of Nail Bed Injuries and Surgical Repair in Children. Int J Med Res Prof. 2017; 3(3):456-58. DOI:10.21276/ijmrp.2017.3.3.097